Laboratory 7





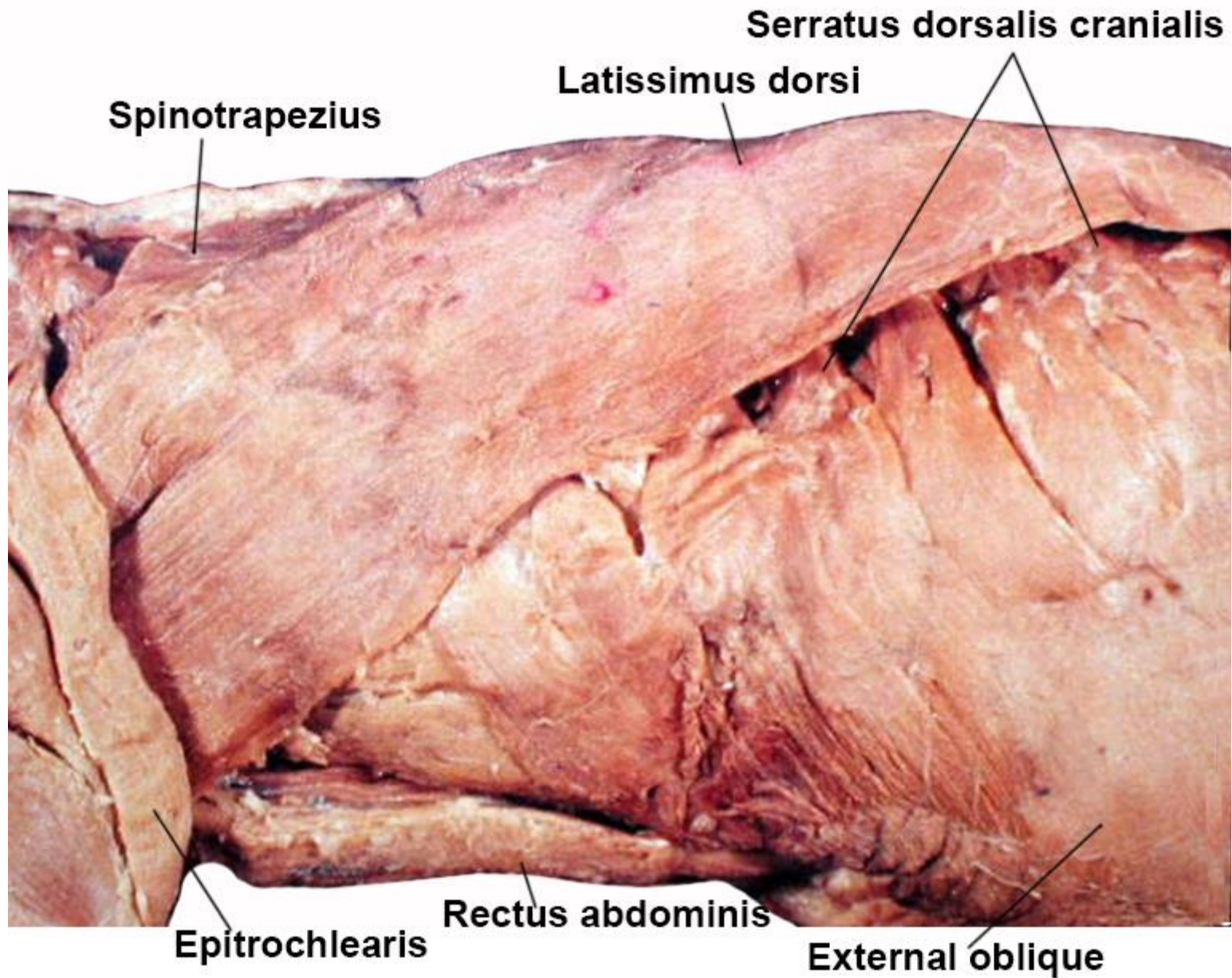

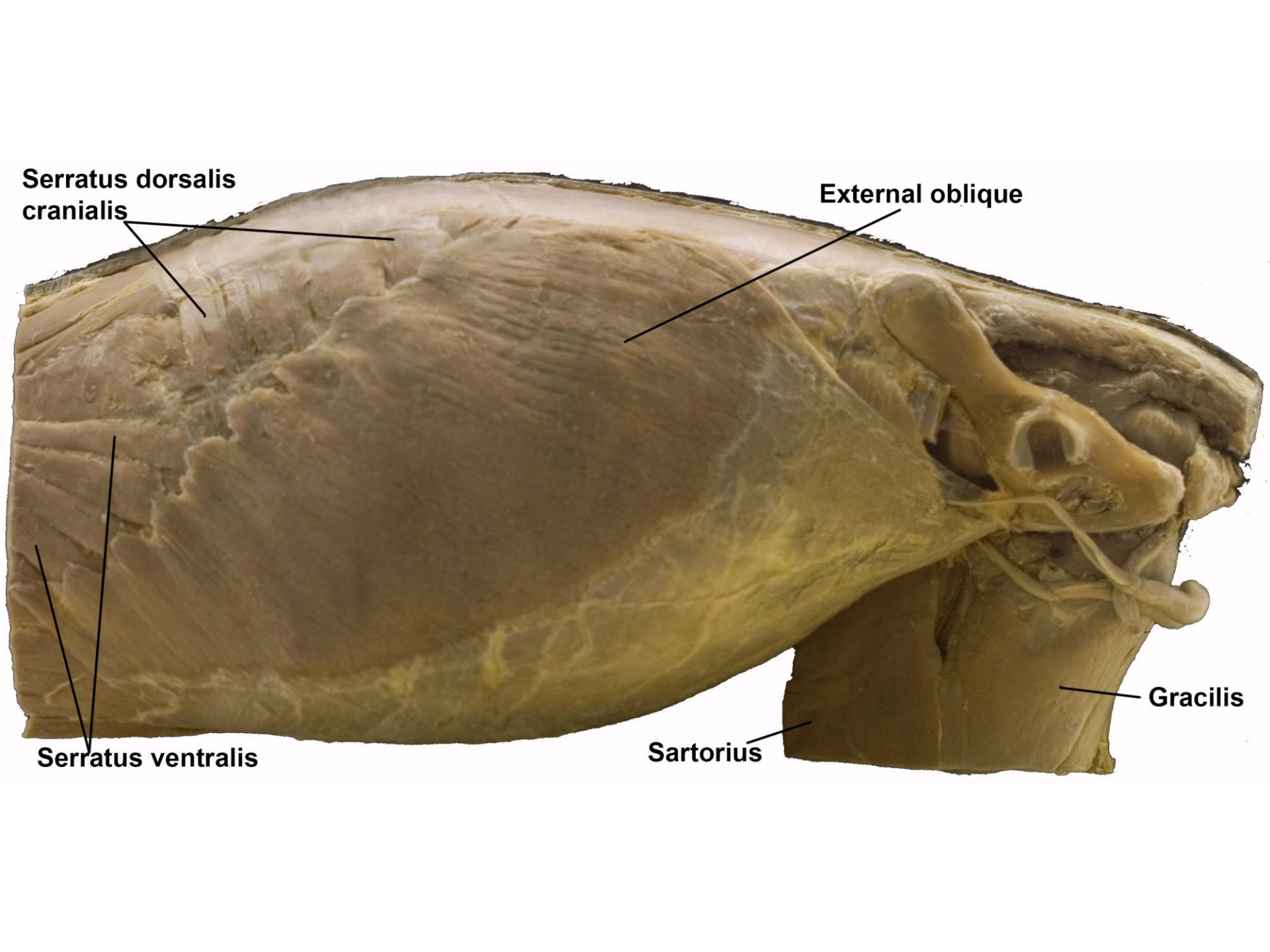

**Serratus dorsalis
cranialis**

External oblique

Serratus ventralis

Sartorius

Gracilis







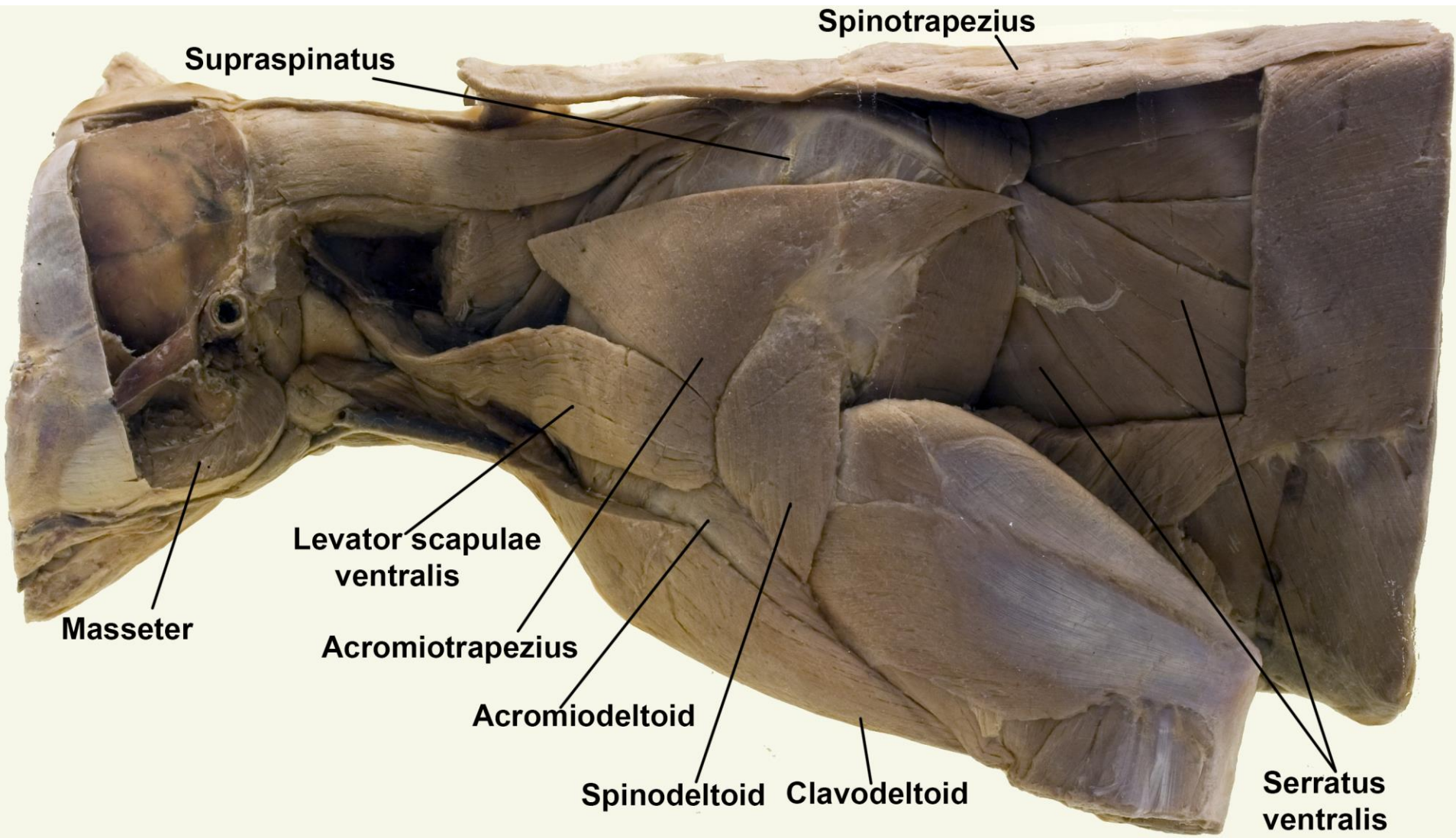

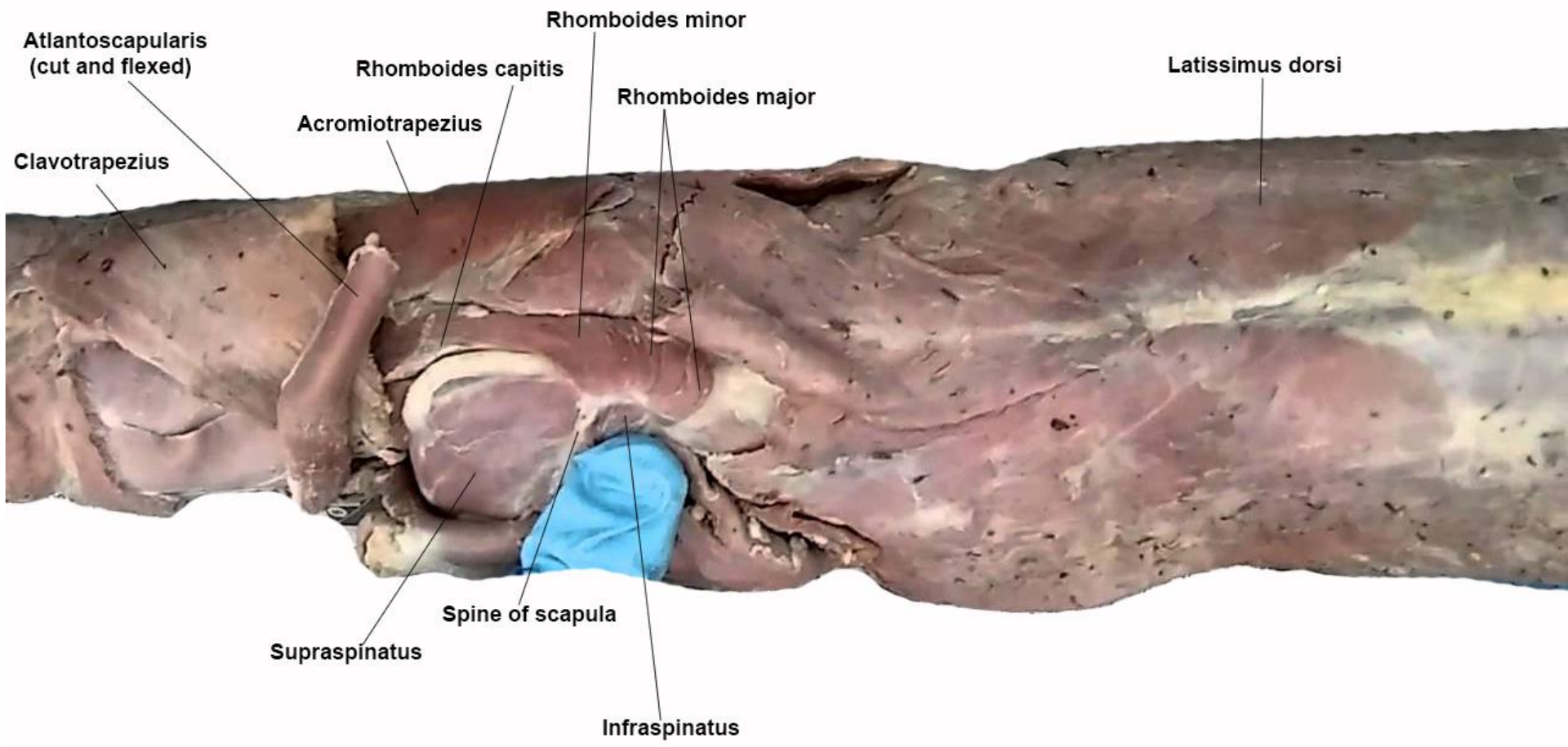

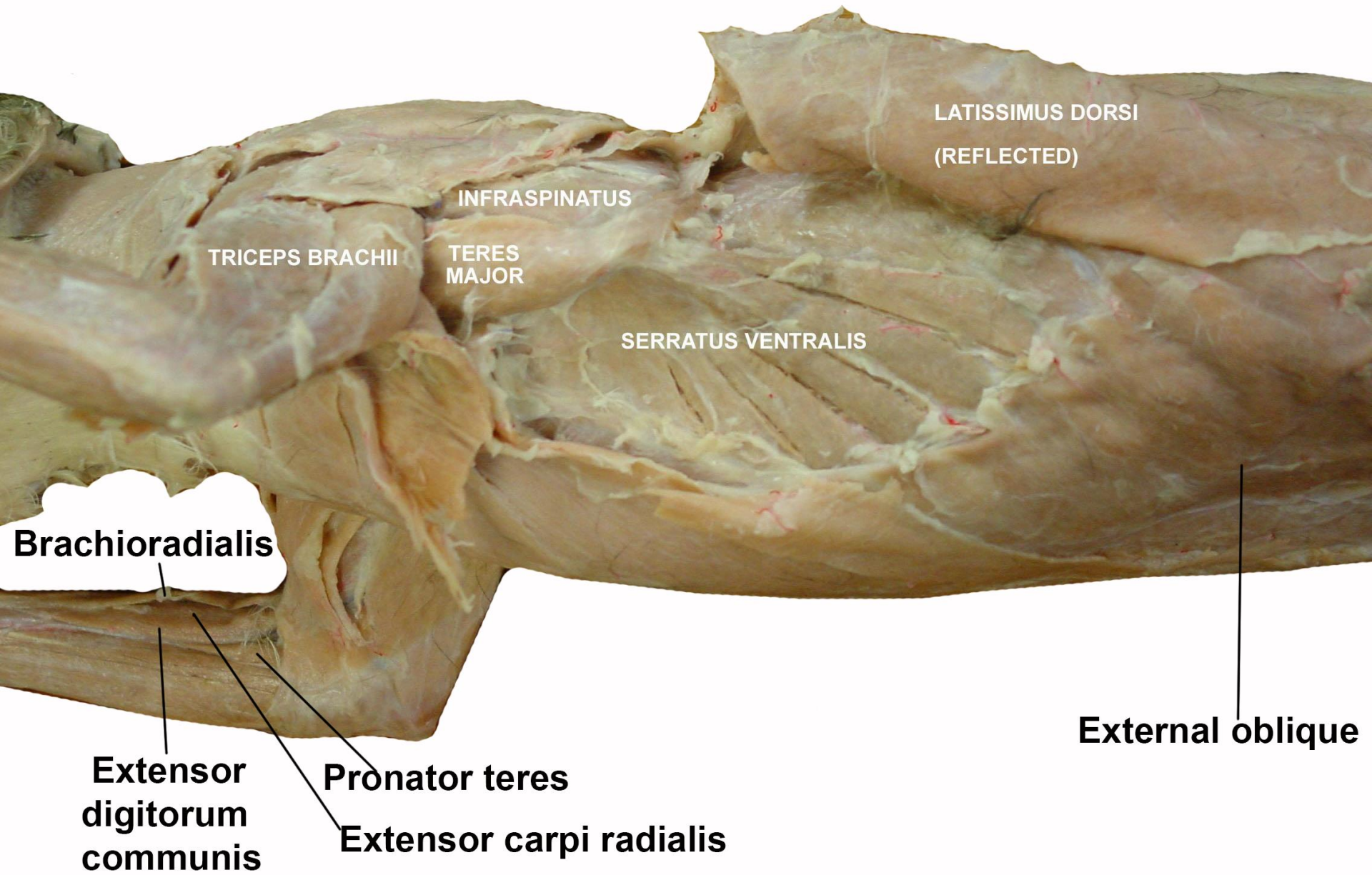

LATISSIMUS DORSI
(REFLECTED)

INFRASPINATUS

TRICEPS BRACHII

TERES
MAJOR

SERRATUS VENTRALIS

Brachioradialis

**Extensor
digitorum
communis**

Pronator teres

Extensor carpi radialis

External oblique

