Female genital organ



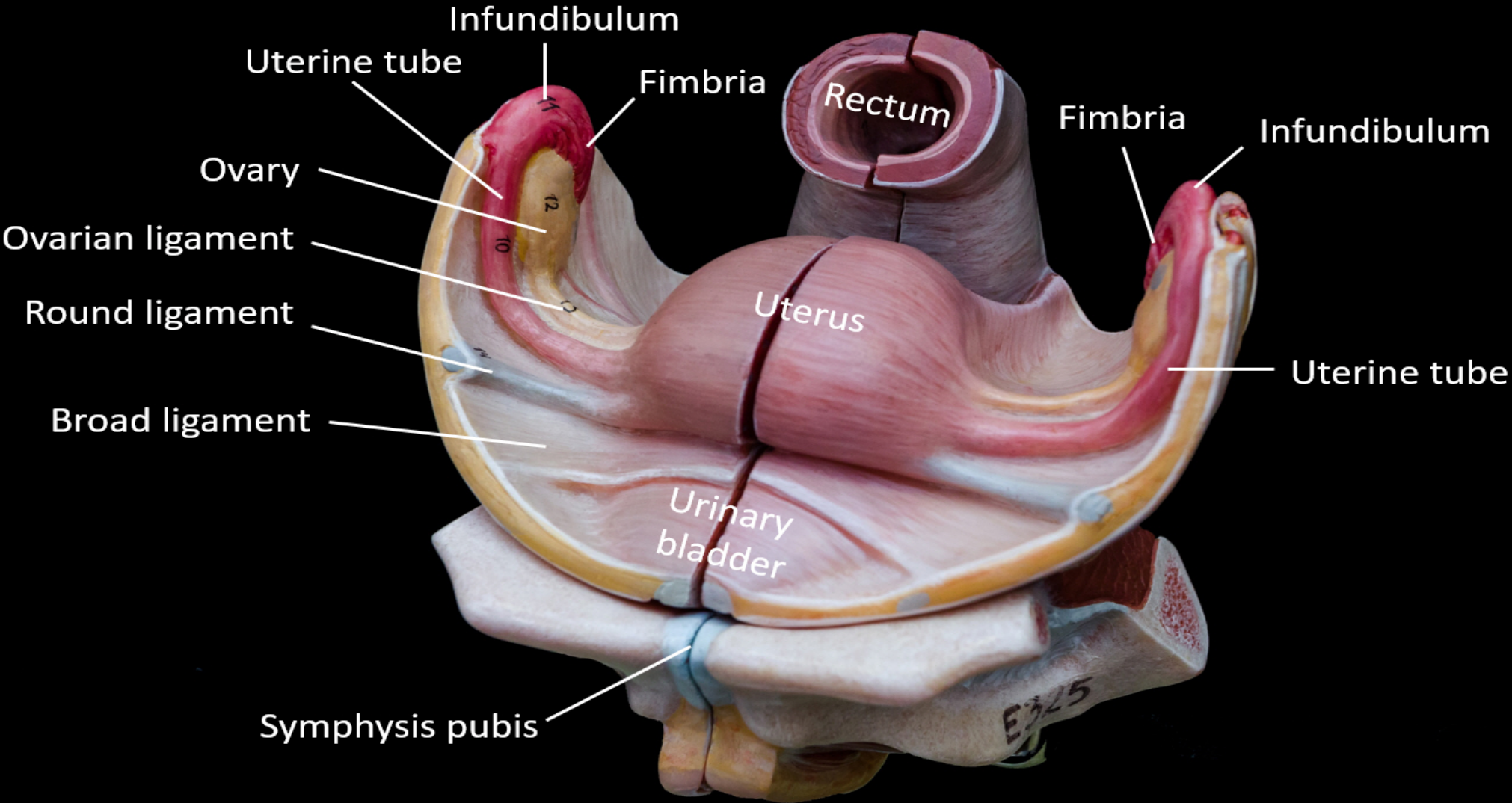

Female genital organ (ventral view)

Urethra

Urinary bladder

Ureter 16

16 Ureter

Vagina

Rectum



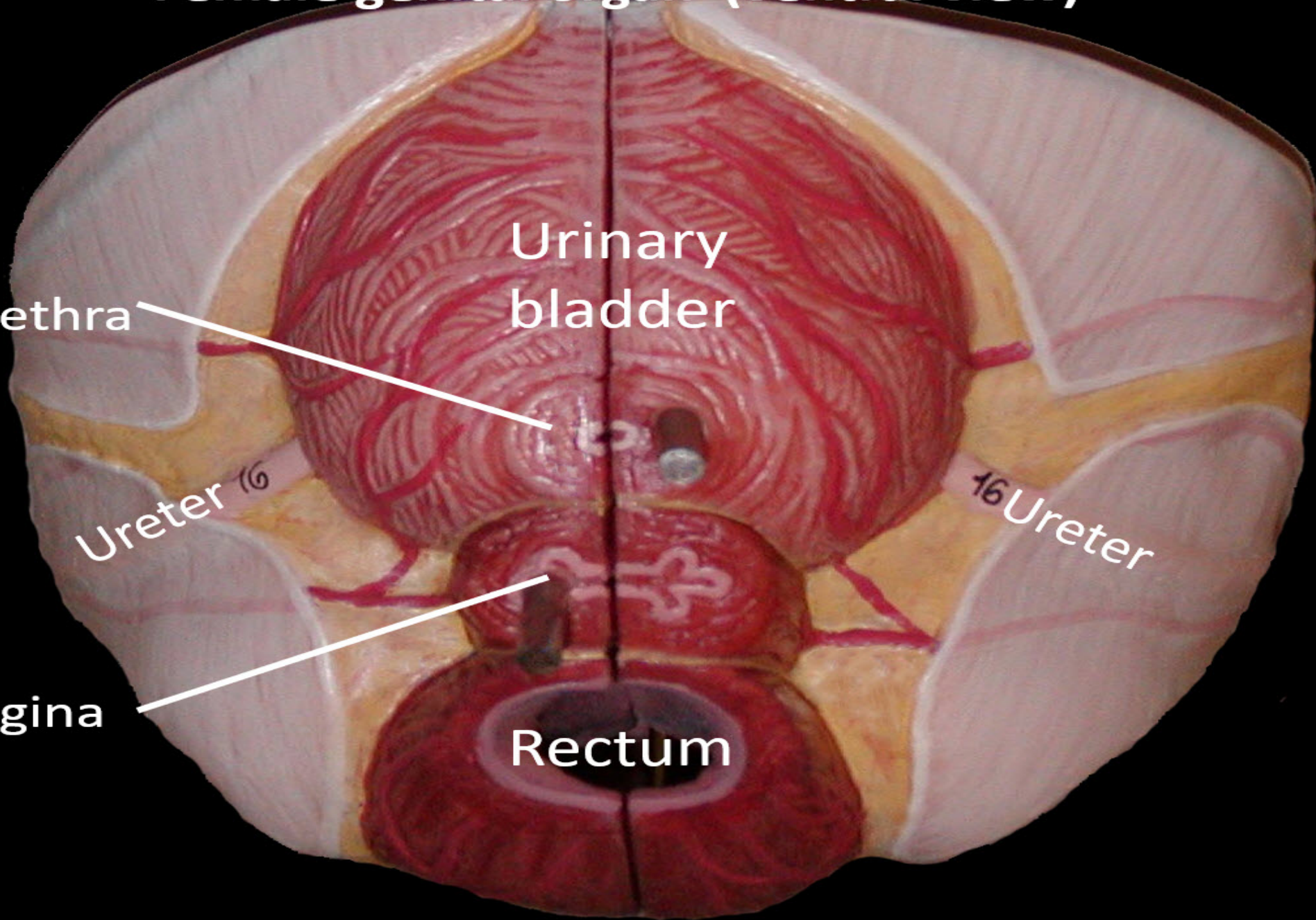

Female genital organ

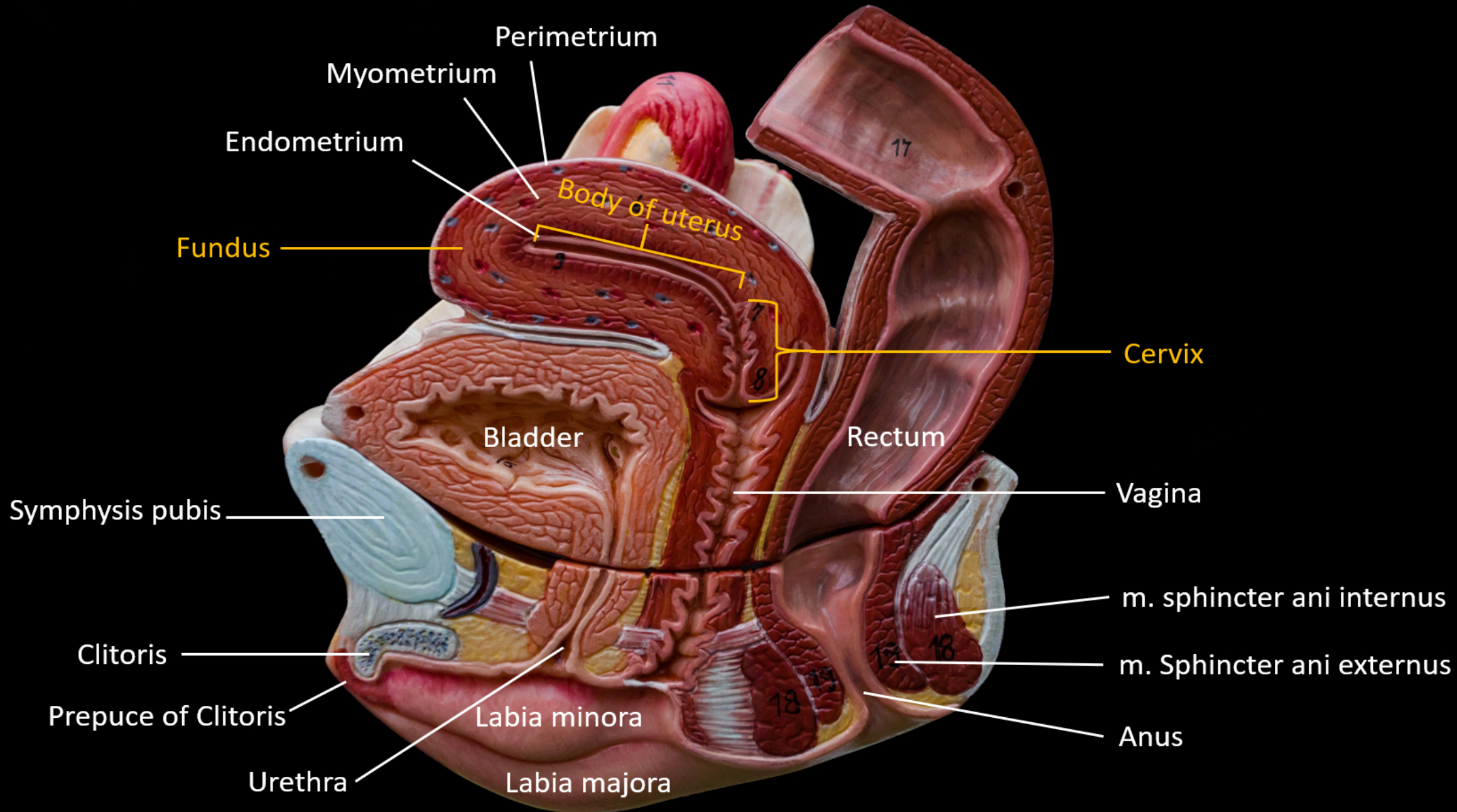

Female genital organ



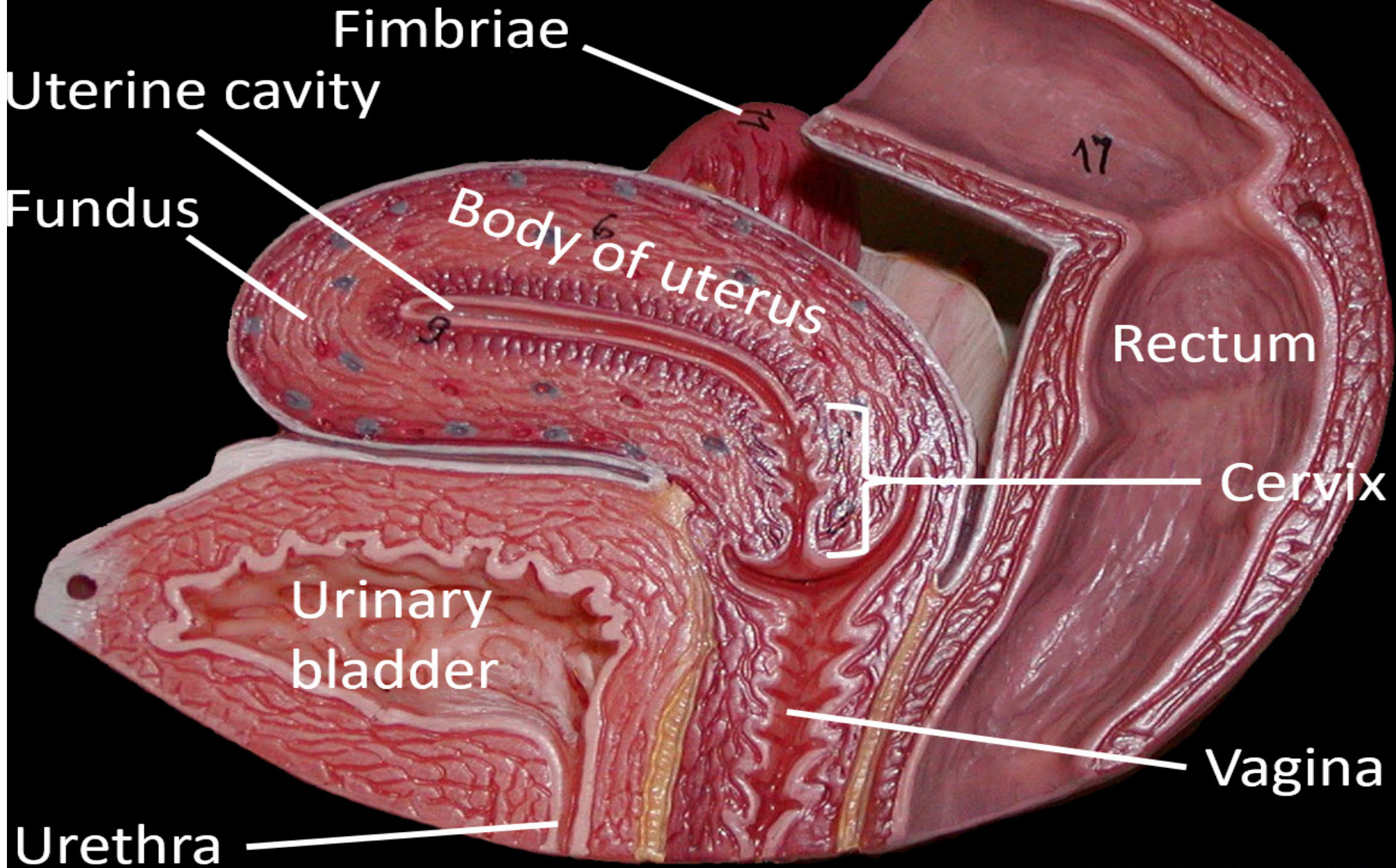

Female genital organ (medial view)

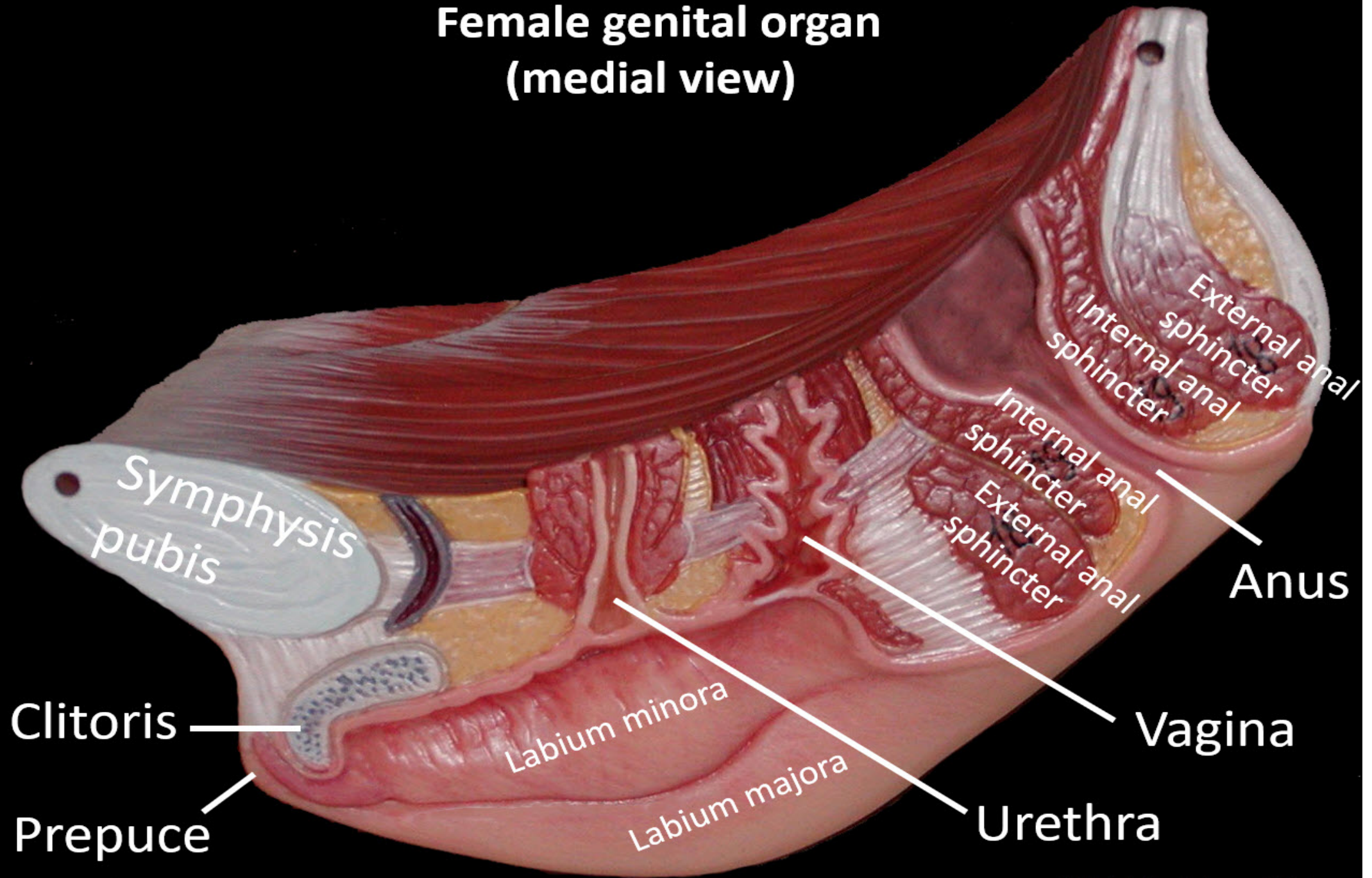

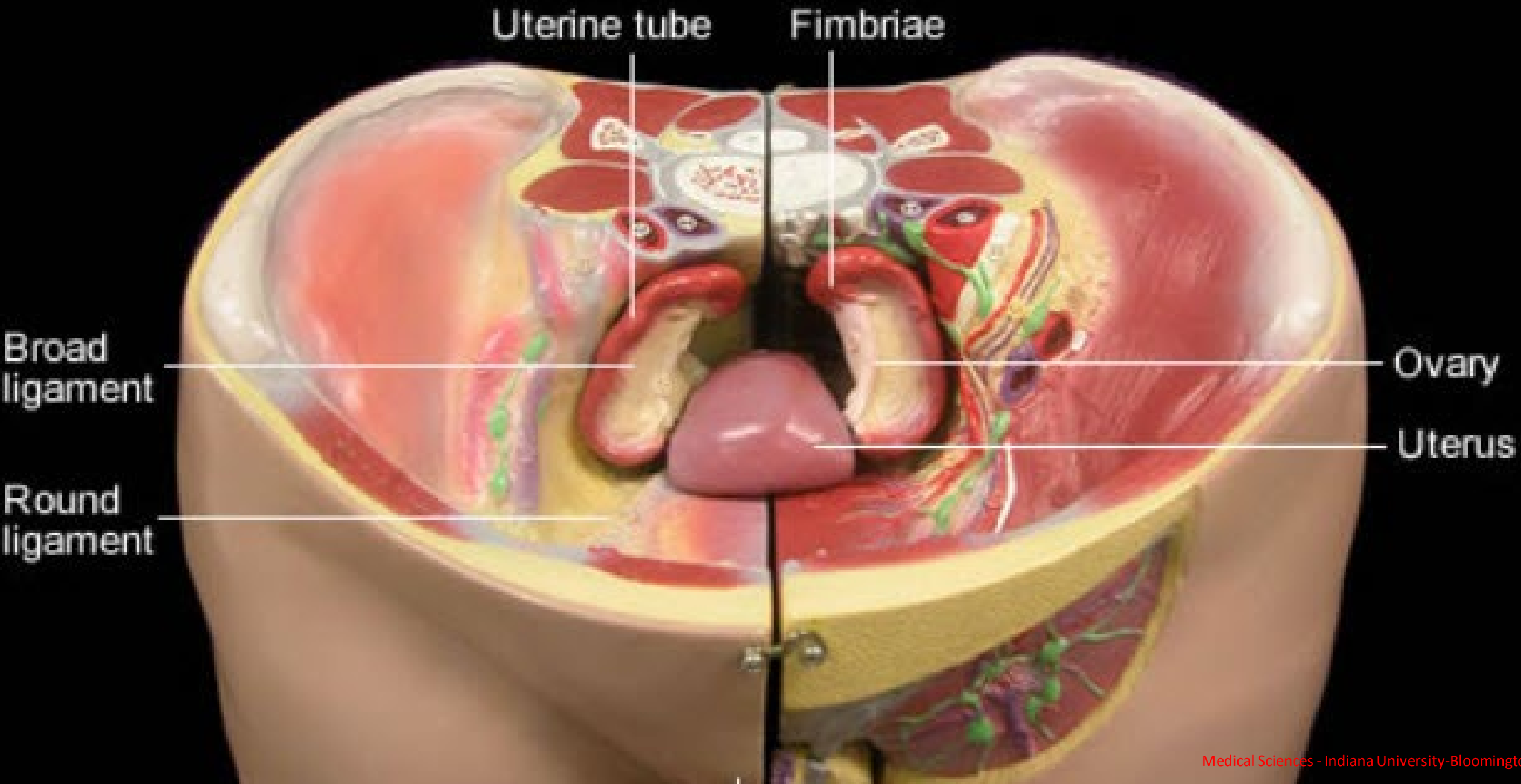

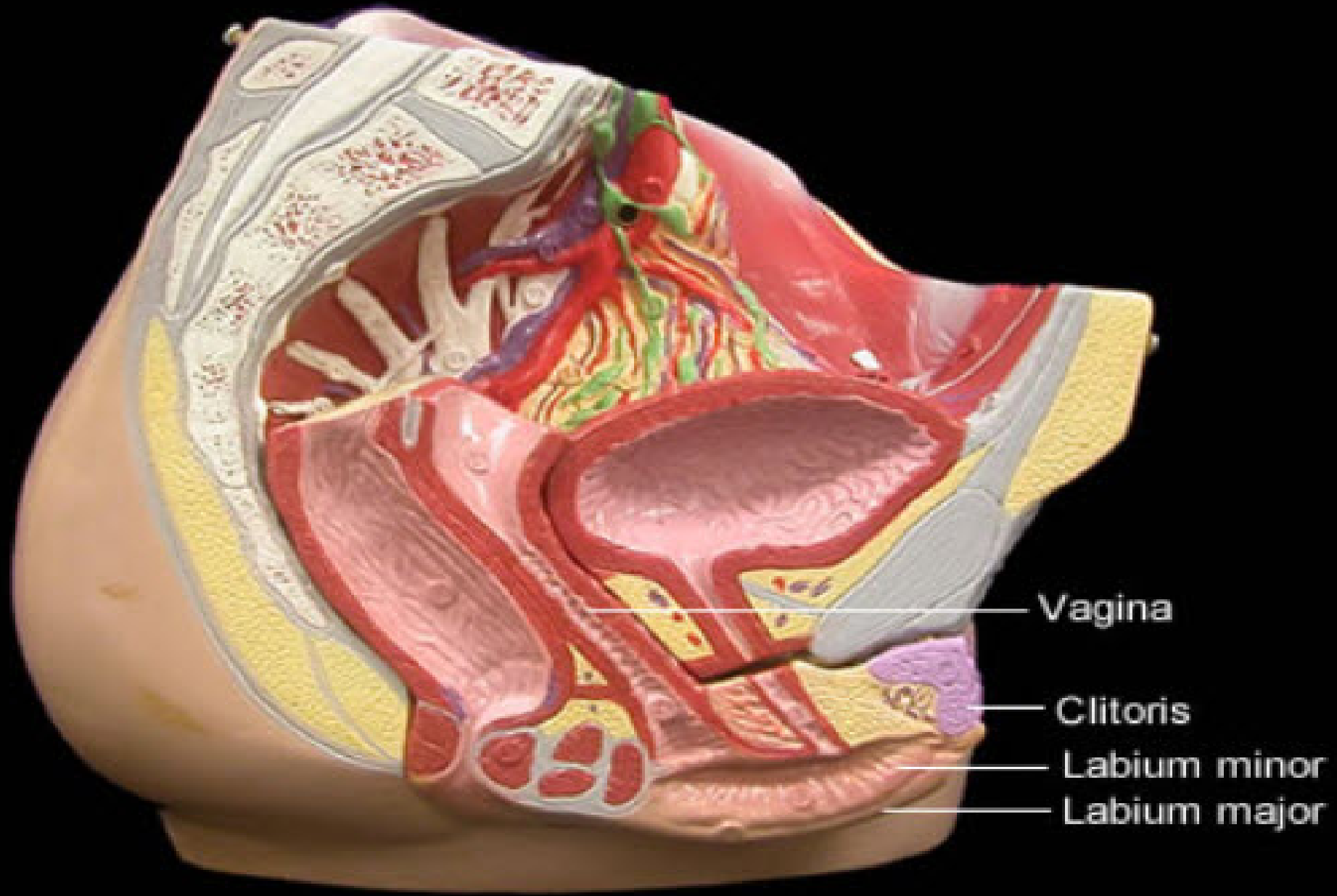

Ovary —————
Uterine tube —————
Round ligament —————
Clitoris —————
Labium major —————

————— Fimbriae
————— Uterus
————— Cervix
————— Vagina

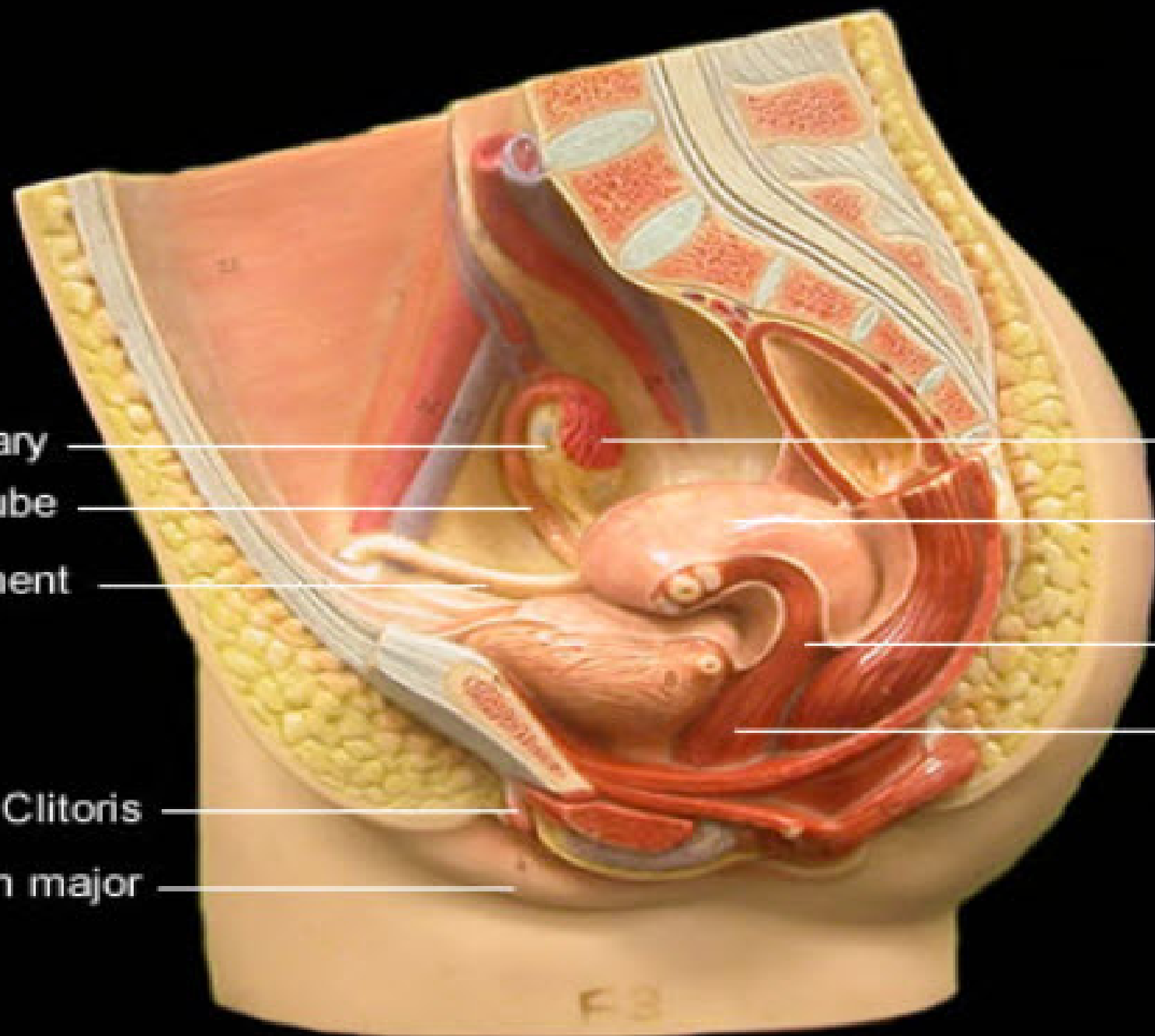

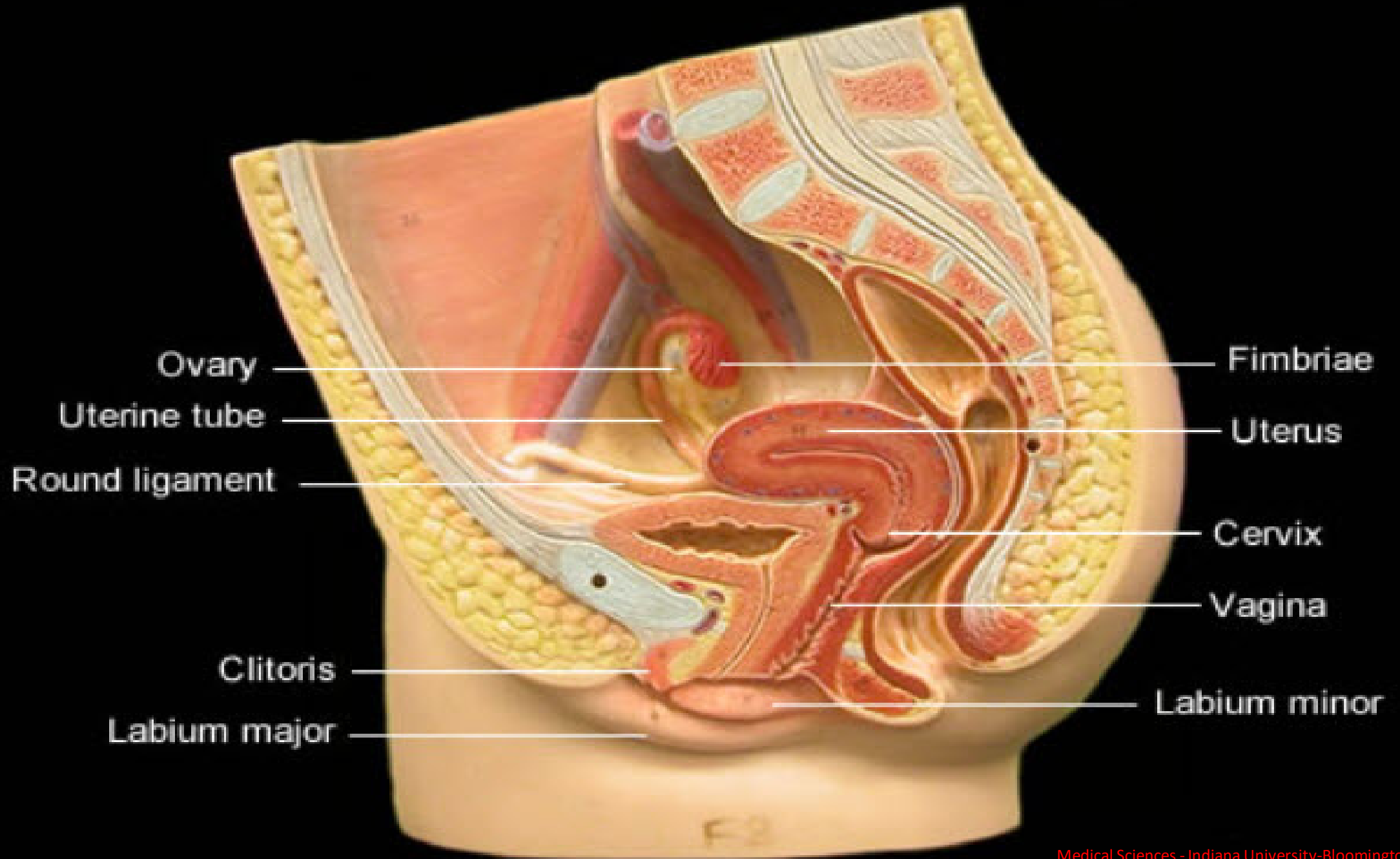

OVARY



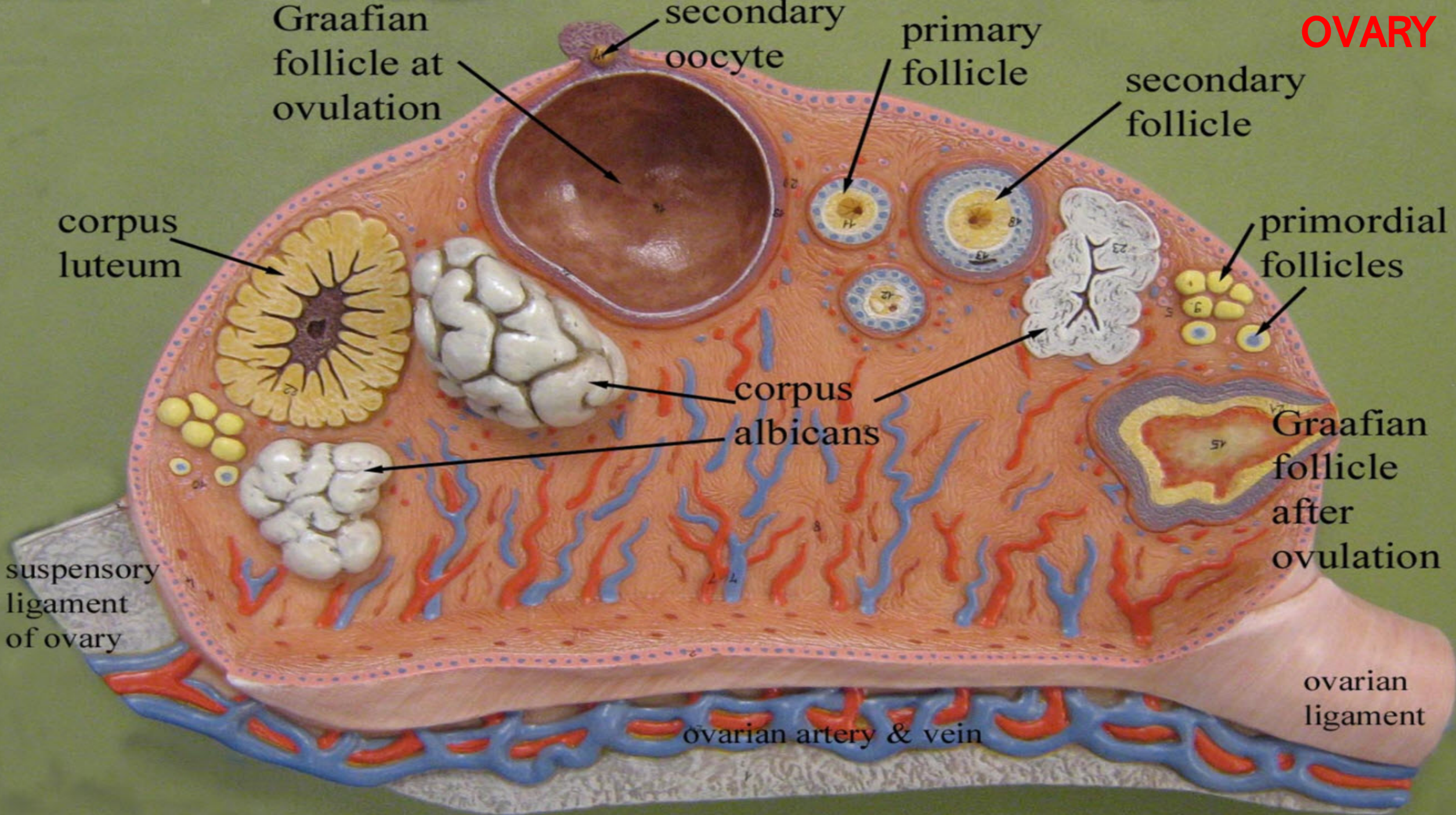

Male genital organ



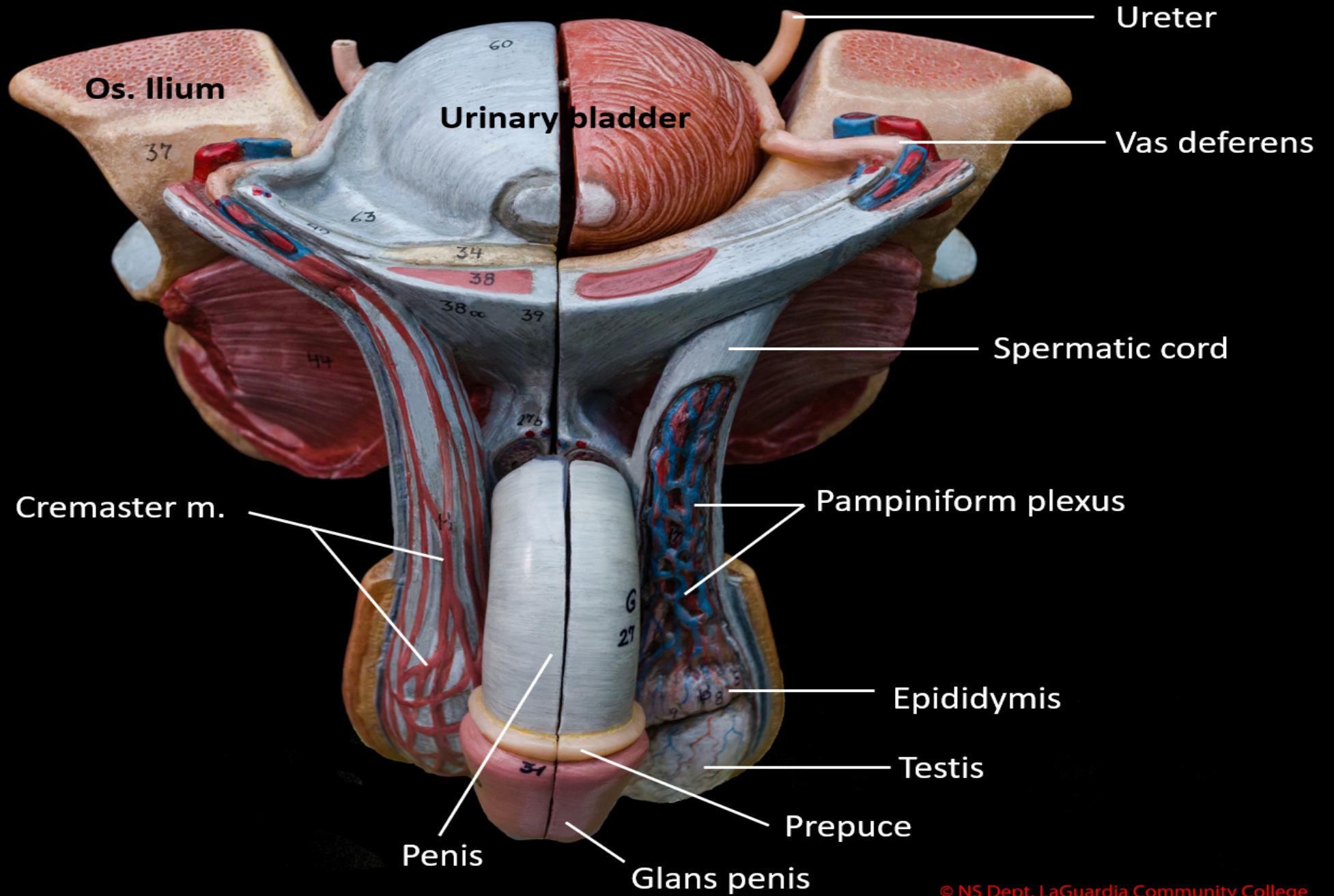

Male genital organ



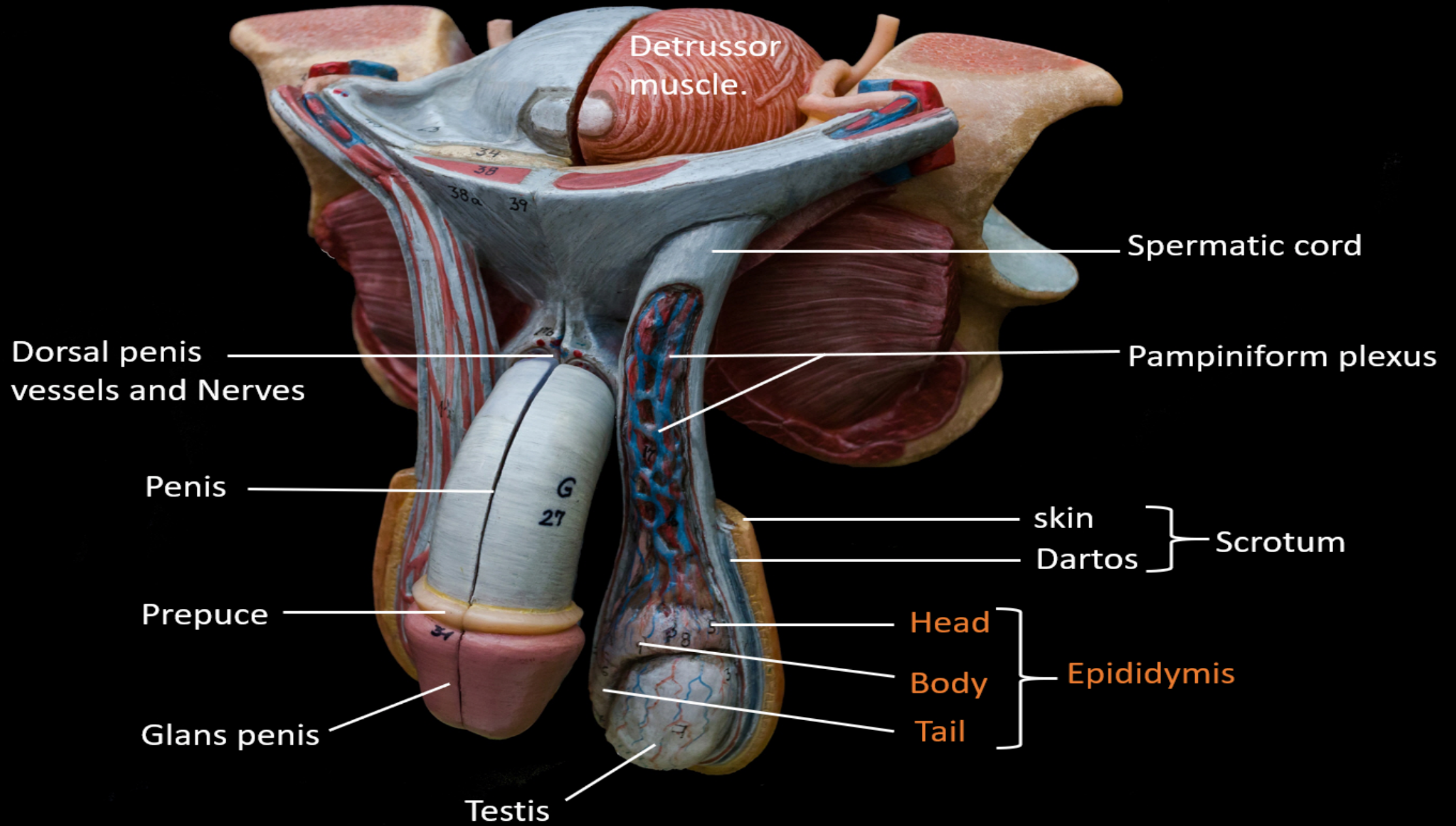

Male genital organ (posterior view)



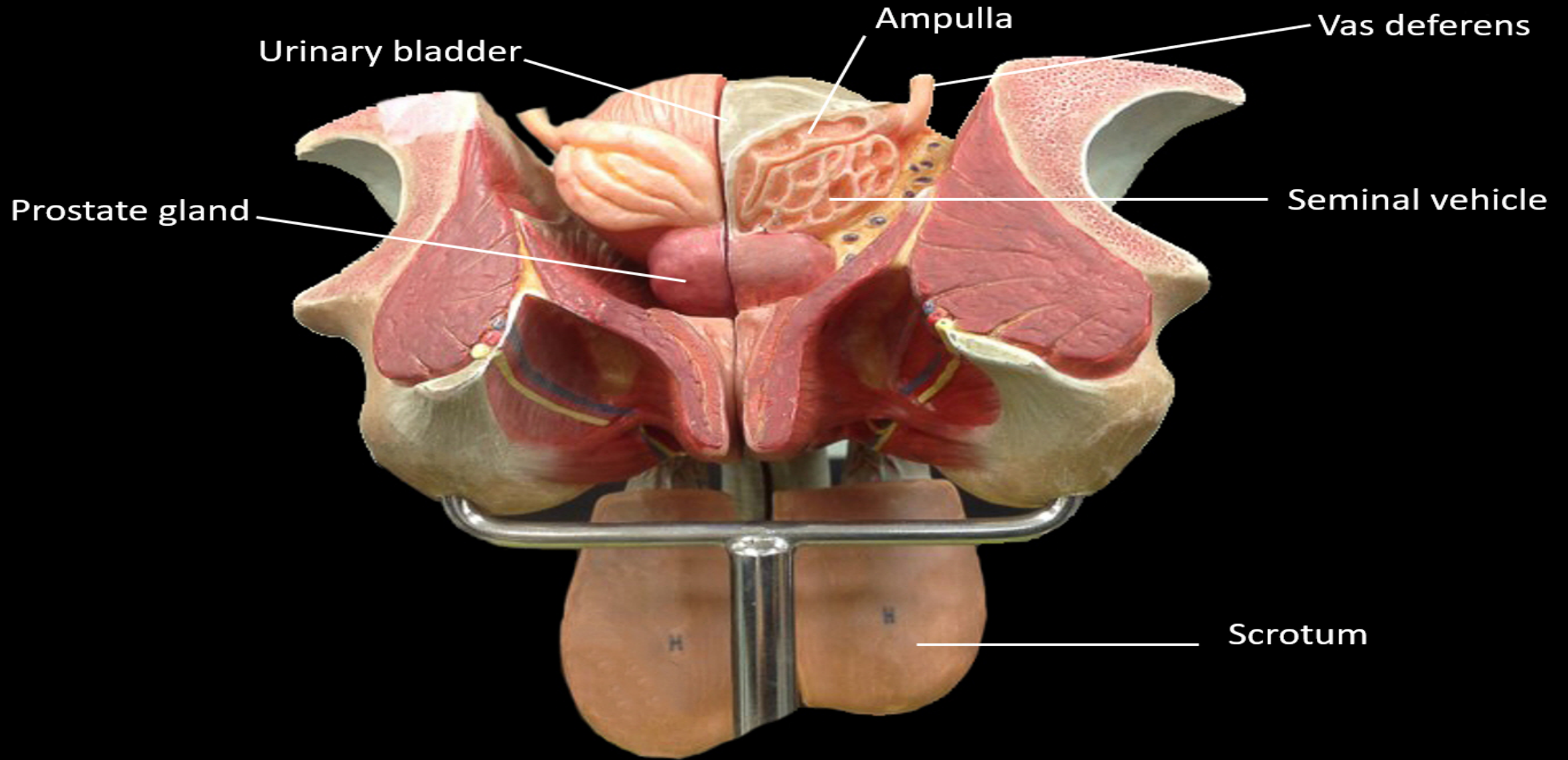

Male genital organ (medial view)

