



- 1 Sternomastoid
- 2 Sternohyoid
- 3 Masseter
- 4 Pectoralis Major
- 5 Pectoralis Minor



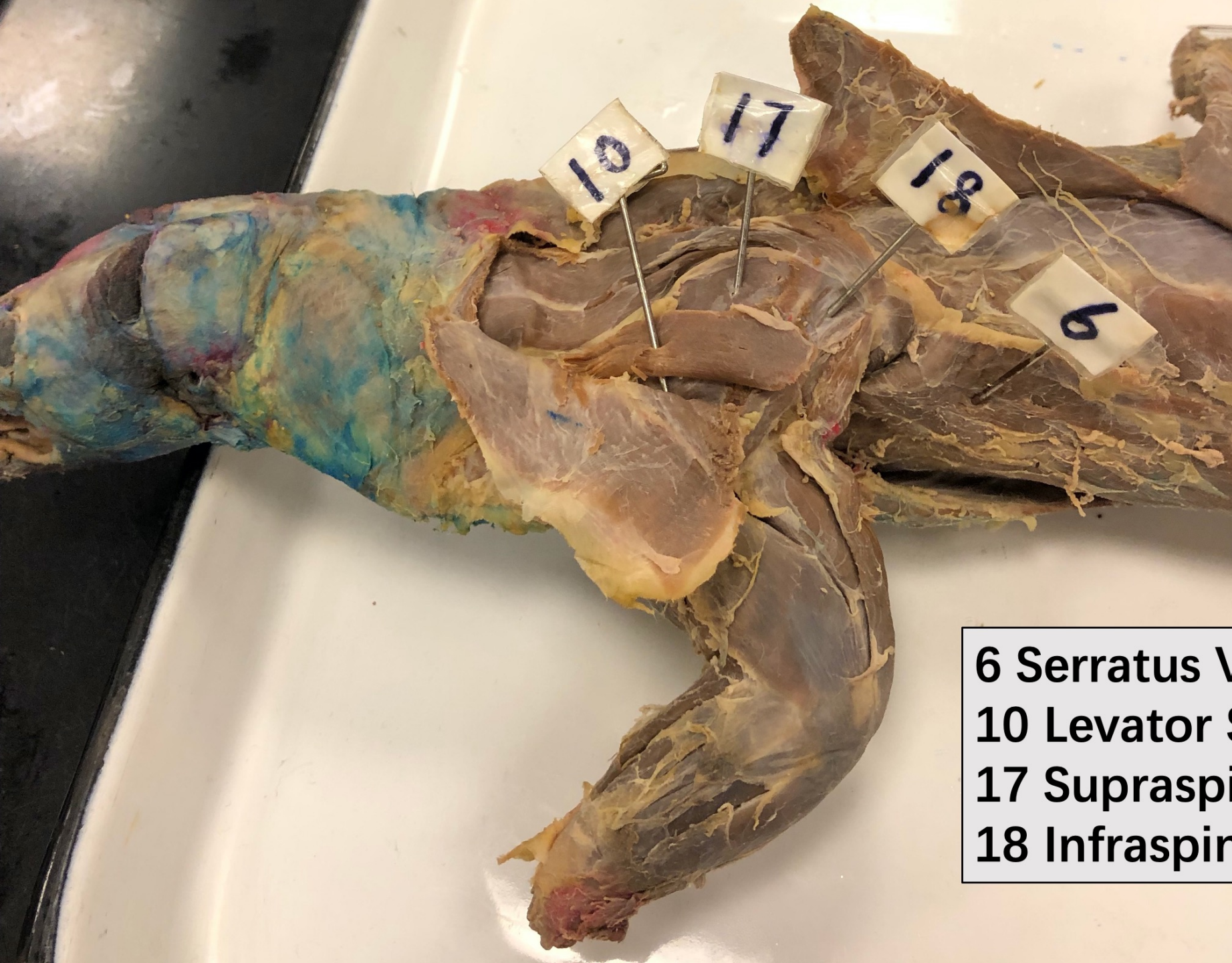

- 6 Serratus Ventralis**
- 10 Levator Scapulae Ventralis**
- 17 Supraspinatus**
- 18 Infraspinatus**



7 Clavotrapezius
8 Acromiotrapezius
9 Spinotrapezius



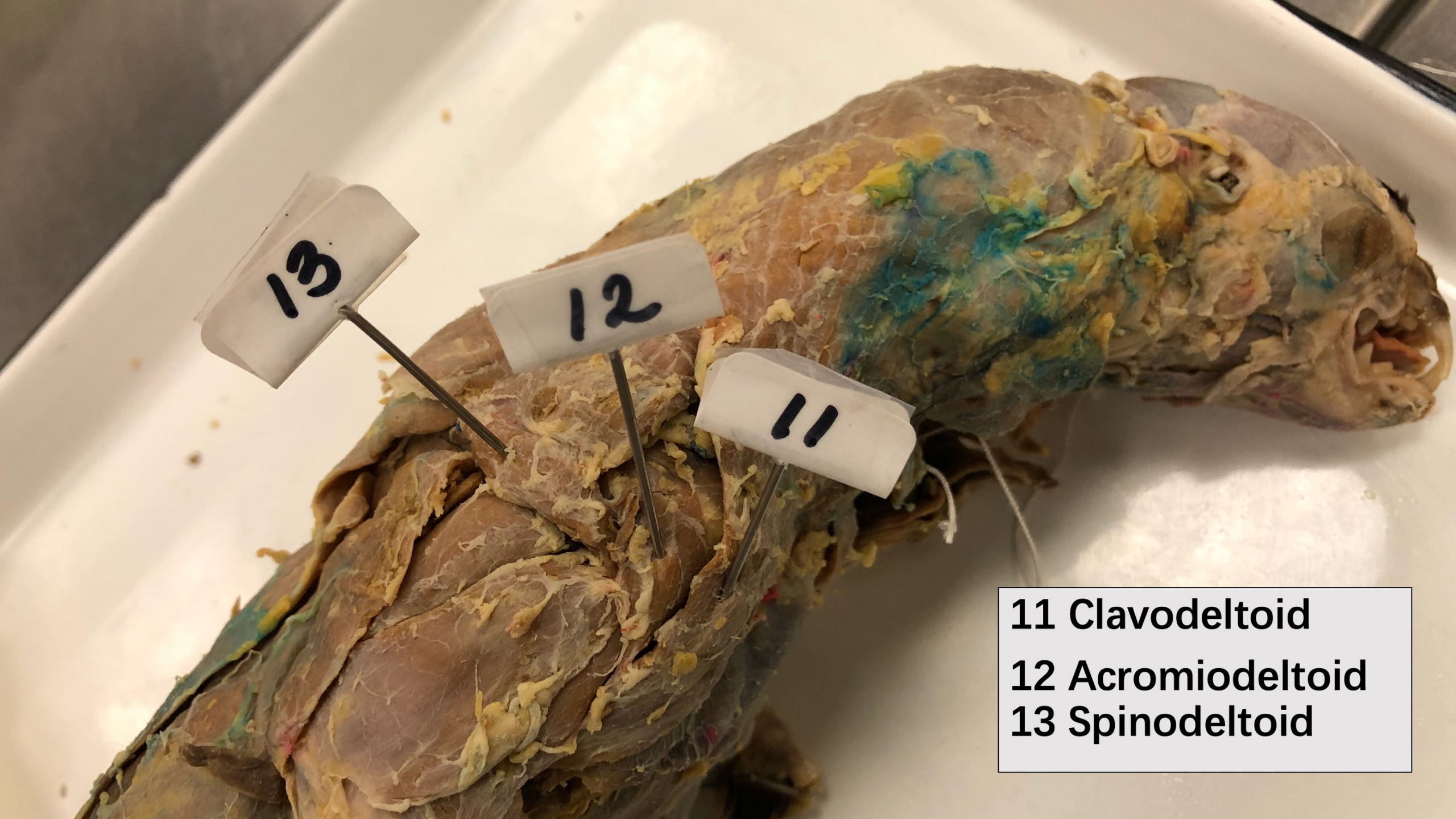

11 Clavodeltoid

12 Acromiodeltoid

13 Spinodeltoid



14 Latissimus dorsi
63 Lumbodorsal fascia



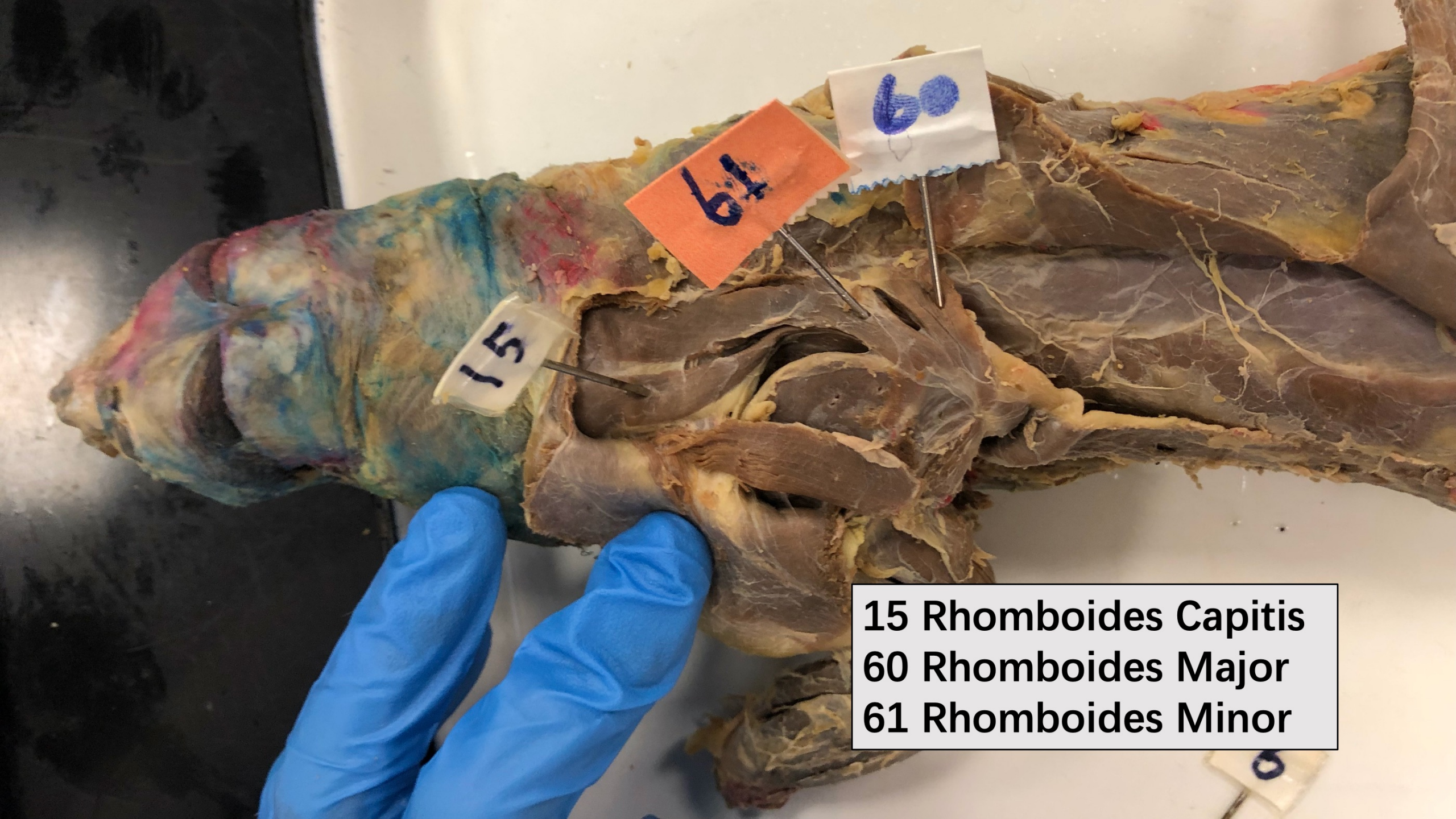

15 Rhomboides Capitis
60 Rhomboides Major
61 Rhomboides Minor



- 6 Serratus Ventralis**
- 10 Levator Scapulae Ventralis**
- 15 Rhomboides Capitis**
- 17 Supraspinatus**
- 18 Infraspinatus**
- 60 Rhomboides Major**
- 61 Rhomboides Minor**



19 External Oblique
20 Internal Oblique
21 Transversus Abdominis
22 Rectus Abdominis
64 Linea Alba



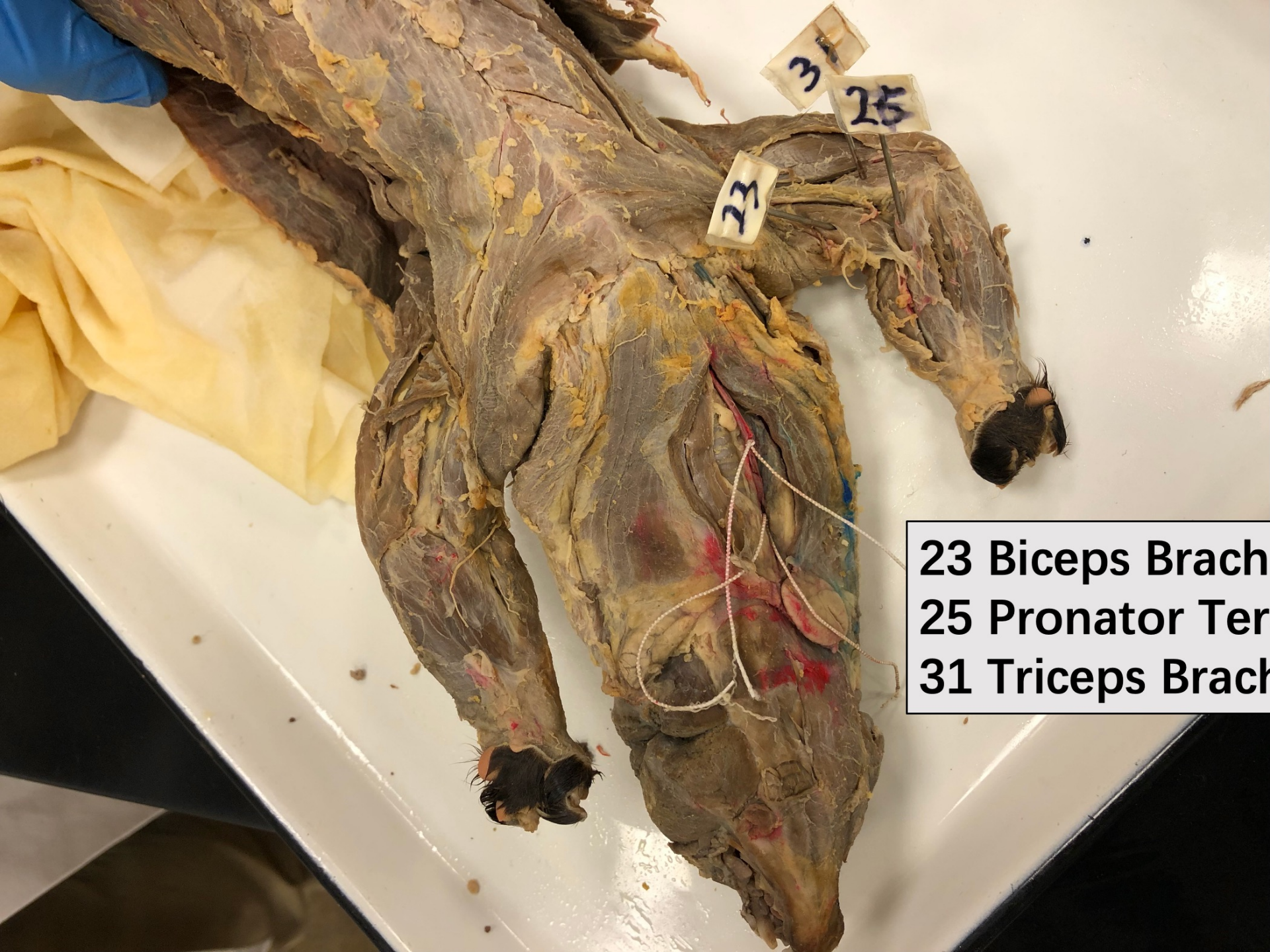

23 Biceps Brachii
25 Pronator Teres
31 Triceps Brachii Medial Head



26 Flexor Carpi Radialis
27 Brachioradialis
28 Flexor Carpi Ulnaris



29 Triceps Brachii Lateral Head
30 Triceps Brachii Long Head
33 Extensor Carpi Radialis Longus



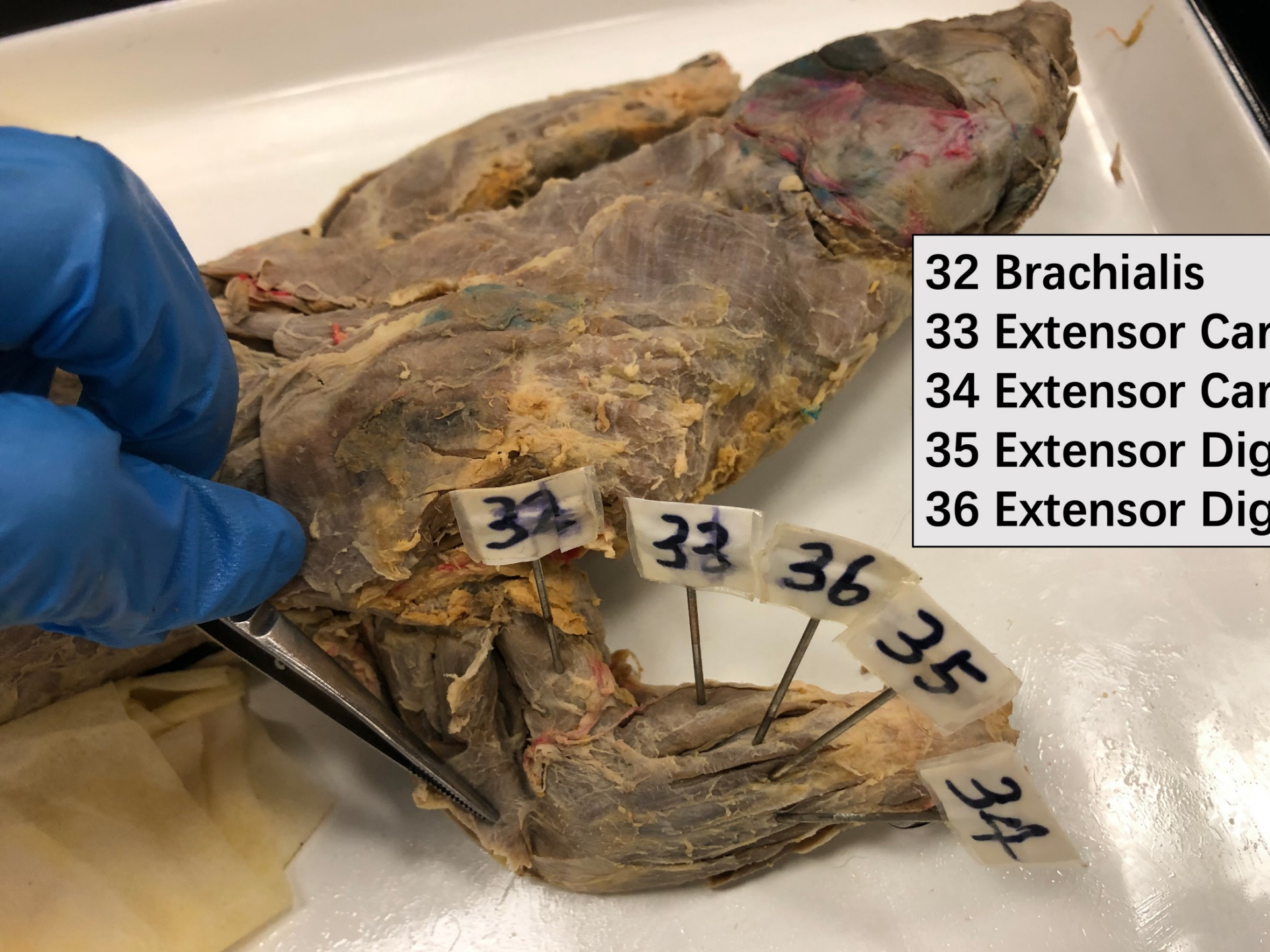

- 32 Brachialis**
- 33 Extensor Carpi Radialis Longus**
- 34 Extensor Carpi Ulnaris**
- 35 Extensor Digitorum Lateralis**
- 36 Extensor Digitorum Communis**



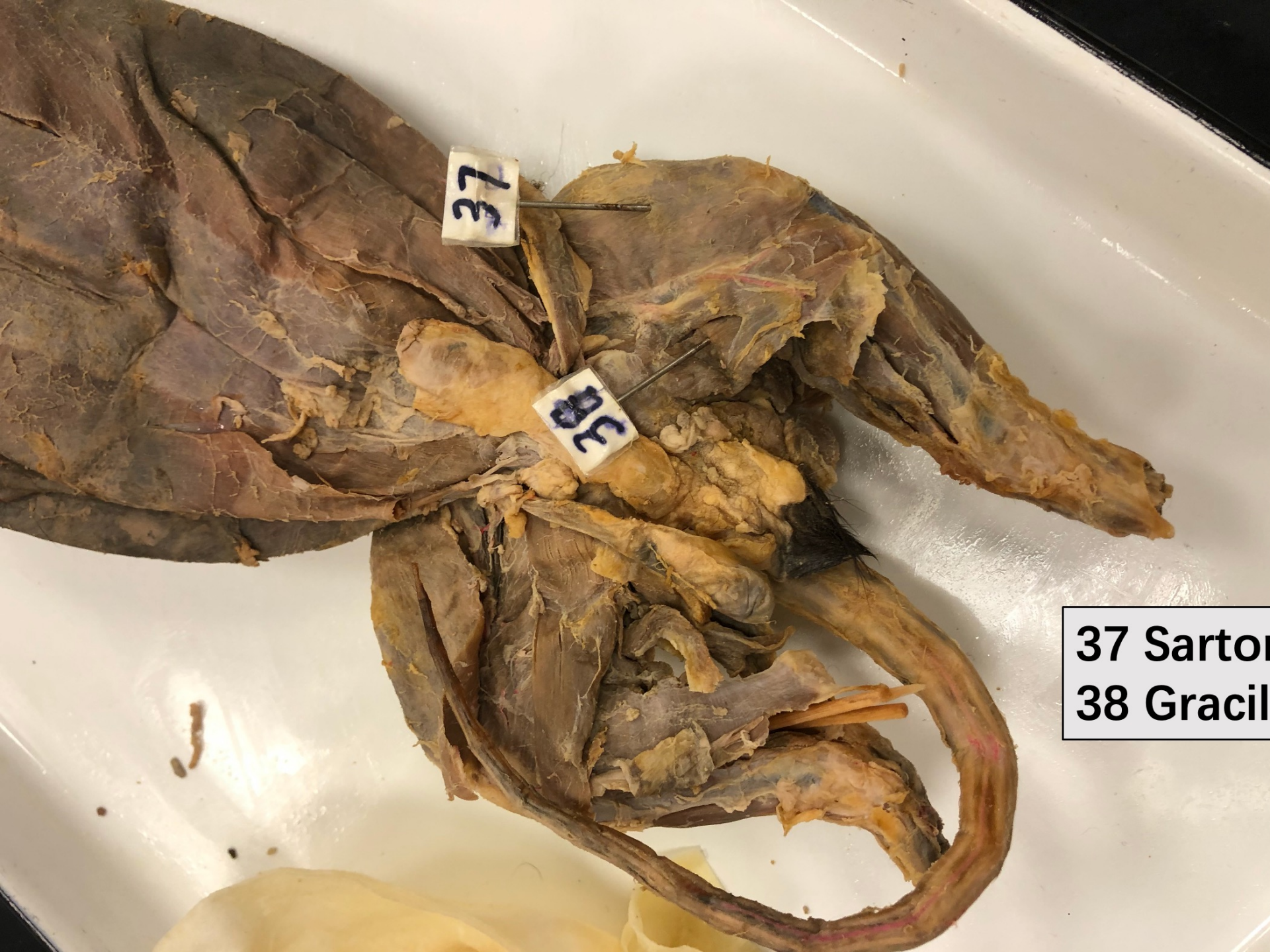

37 Sartorius
38 Gracilis



- 40 Adductor Femoris**
- 41 Adductor Longus**
- 42 Pectineus**
- 43 Iliopsoas**



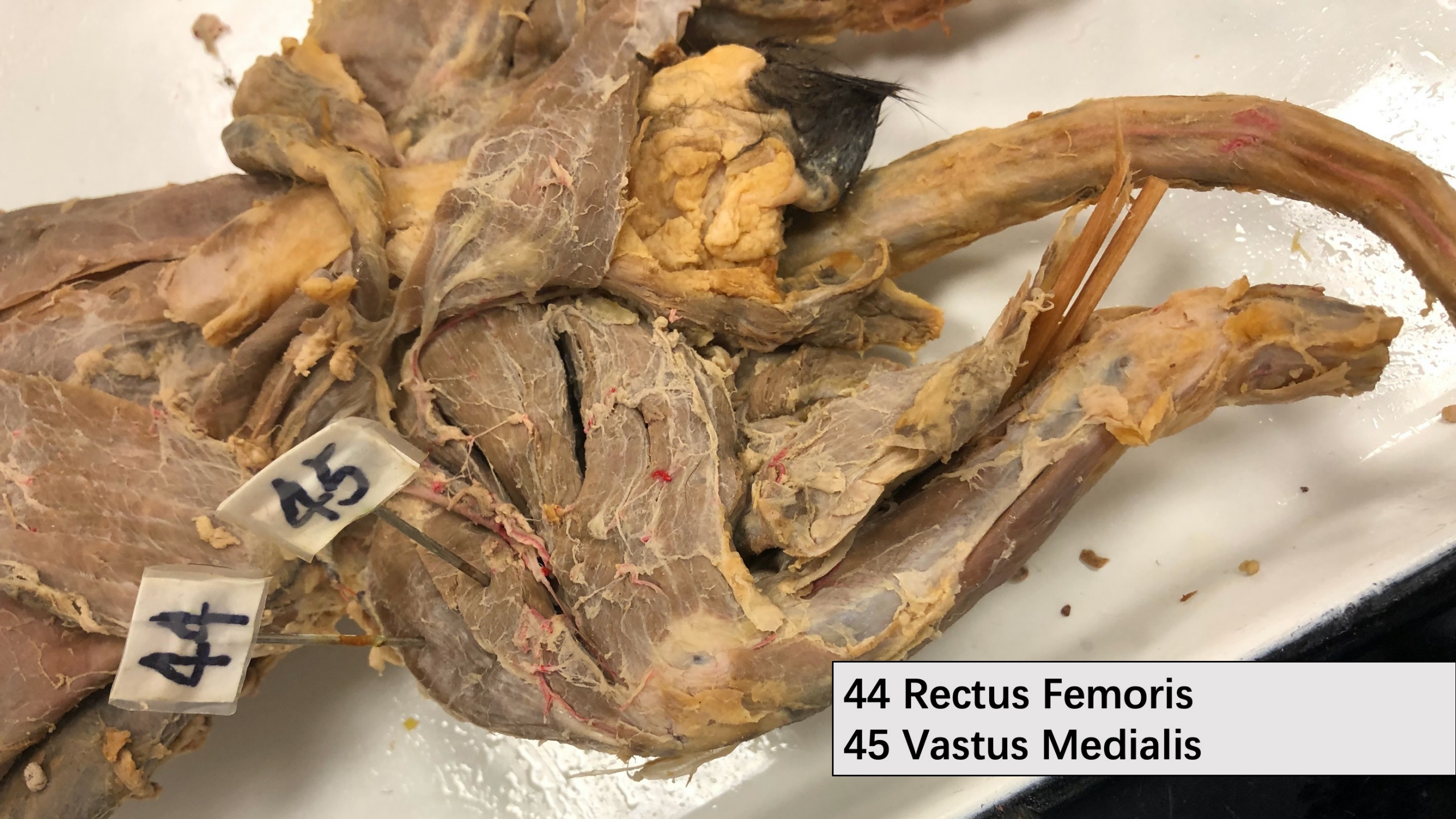

44 Rectus Femoris
45 Vastus Medialis



46 Tensor Fascia Lata



39 Semimembranosus
48 Semitendinosus



47 Biceps Femoris

48 Semitendinosus

49 Caudofemoralis



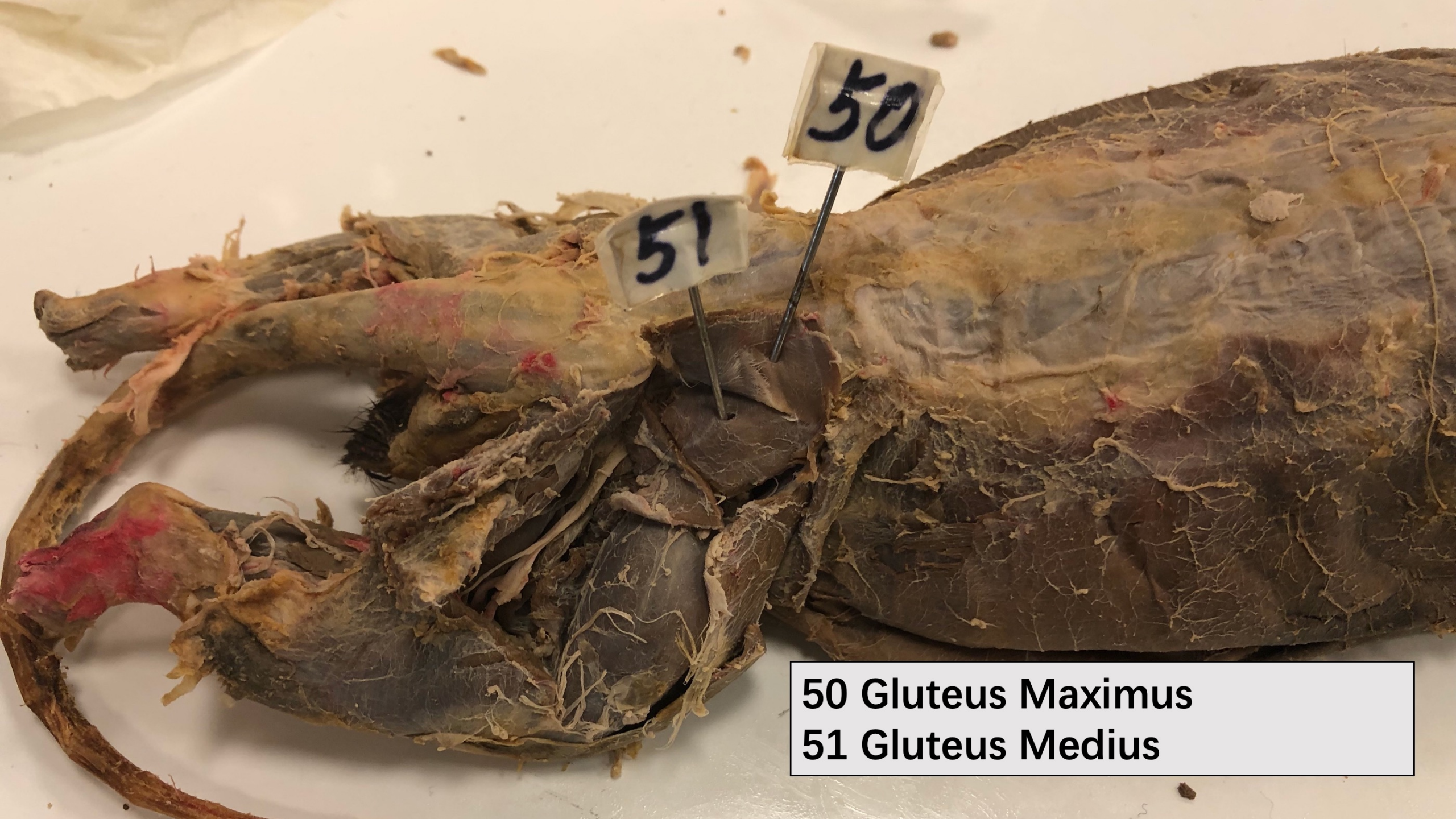

50 Gluteus Maximus
51 Gluteus Medius



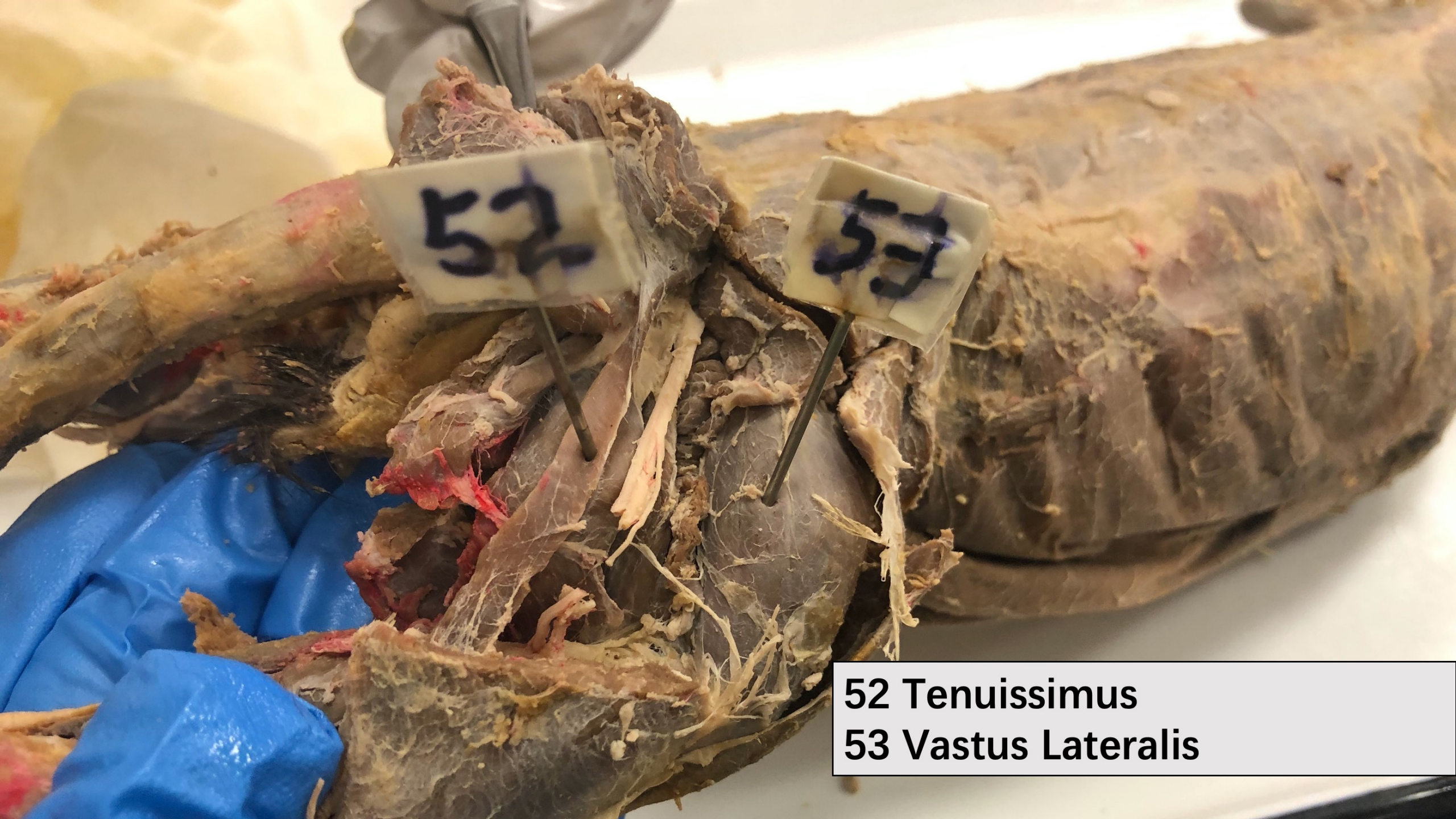

52 Tenuissimus
53 Vastus Lateralis



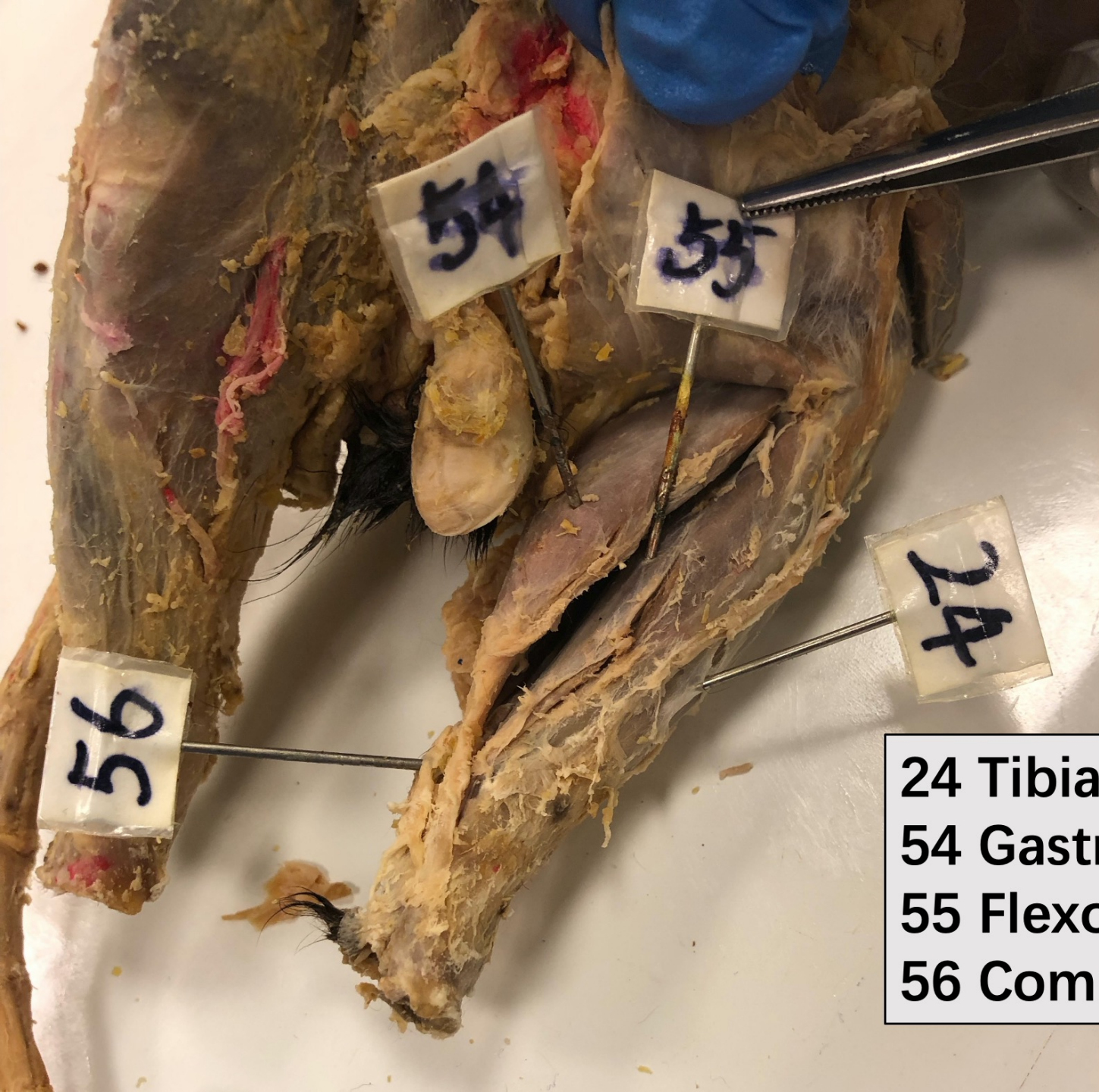

24 Tibialis Cranialis

54 Gastrocnemius (Medial Head)

55 Flexor Digitorum Longus

56 Common Calcaneal Tendon



- 24 Tibialis Cranialis**
- 57 Gastrocnemius (Lateral head)**
- 58 Extensor Digitorum Longus**
- 59 Peroneus (Fibularis) Longus**